CASE REPORT

VAKA TAKDİMİ

Occurrence of an abnormal one-eyed black anglerfish *Lophius budegassa* (Spinola, 1807) from Central Aegean Sea, Turkey

Orta Ege Denizi, Türkiye'de anormal tek gözlü fener balığı *Lophius budegassa (Spinola, 1807*)'nın bulunuşu

Ahmet Mert Şenbahar^{1*} • Okan Özaydın²

¹ Department of Basic Sciences, Faculty of Fisheries, Ege University; Izmir, Turkey ² Department of Basic Sciences, Faculty of Fisheries, Ege University; Izmir, Turkey

*Corresponding author: a.mertsenbahar@gmail.com

Received date: 29.04.2019 Ac

Accepted date: 05.09.2019

http://orcid.org/0000-0001-6613-8932
http://orcid.org/0000-0003-0198-4286

How to cite this paper:

Şenbahar, A.M. & Özaydın, O. (2019). Occurrence of an abnormal one-eyed black anglerfish *Lophius budegassa* (Spinola, 1807) from Central Aegean Sea, Turkey. *Ege Journal of Fisheries and Aquatic Sciences*, 36(4), 401-403. DOI: 10.12714/egejfas.36.4.12

Abstract: During the seasonal trawling studies between September 2017 and August 2018, one specimen of the *Lophius budegassa* (Spinola, 1807) was found as one-eyed. This is the first record of this type, morphological abnormality of this fish species from Aegean Sea. Abnormality could be caused by environmental or genetic factors. The other reason might be a one-eyed specimen could be attacked by other carnivores when specimens at early stages. However, based on morphological investigations there were no visible assault scar or wound lesion were found on orbital skin tissue.

Keywords: One-eyed, abnormality, Lophius budegassa, Central Aegean Sea

Öz: Eylül 2017 – Ağustos 2018 tarihleri arasında gerçekleşen mevsimsel trol örneklemeleri sırasında bir adet *Lophius budegassa* (Spinola, 1807) bireyi tek gözlü olarak bulunmuştur. Bu tip bir bildiri Akdeniz'de morfolojik anormallik olarak bu tür için bir ilktir. Anormallik faktörü çevre ve genetik kaynaklı olabileceği gibi diğer bir sebep olarak, tek gözlü bireyin erken büyüme evrelerinde yırtıcılar tarafından saldırıya uğramış olduğudur. Ancak morfolojik incelemeler sonucunda orbital deri dokusunda görünür hiçbir yara izi ve yara lezyonu görülmemiştir.

Anahtar kelimeler: Tek gözlülük, Anormallik, Lophius budegassa, Orta Ege Denizi

INTRODUCTION

Black-bellied angler Lophius budegassa occurs shallow waters to down to depths and they feed on benthic species, fish and crustaceans because they are carnivorous (Whitehead, 1986). Black anglerfish are typical bottom living species, the former having a depth range between 70 m and 800 m and the latter extending to depths >1000 m (Dardignac, 1988). Also, these two species are important in European fisheries. Anglerfish are known to be one of the top demersal predators in European waters. However, despite their high economic value, little is known about their biology and ecology (Farina et al., 2008; Landa et al., 2001; Issac et al., 2017). Black anglerfish has a more southern distribution therefore Mediterranean and Eastern North Atlantic from British Isles to Senegal (Fishbase, 2019). Anglerfishes are gaining high economic value day by day and becoming demand species in Turkish fish markets.

Diagnosis of *Lophius budegassa*; dorsal fin ray; 8 or 9 anal fin rays; 22-26 pectoral fin rays; length of third dorsal fin spine greater than snout width but less than distance between posterior frontal spines; length of forth dorsal fin spine approximately equal to snout width; esca a simple pennant-like flap; peritoneum dark (Caruso, 1983). So far, there is no explanatory study has been made about the cause of

monocularism or being one-eyed of Lophius budegassa. The aim of this study is to identify this morphological abnormality and report this case.

MATERIALS AND METHODS

During the seasonal trawling studies between September 2017 and August 2018, one specimen of *L. budegassa* specimen were captured in offshore of Karaburun – Foça side of Turkey, $38^{\circ}46'58.89"$ N - $26^{\circ}24'38.10"$ E (Figure 1). All the trawls occurred between 45 - 360 m. However, there is no certain data of bathymetric existence of this abnormal specimen. One-eyed individual transported from the vessel with ice filled styrofoam box and were kept in the freezer. The morphometric features of the sample was measured. The total height measurement of the sample was measured with a 1 mm precision measuring board and the weight was measured with an electronic weighting machine with 0.01 g sensitivity.

RESULTS AND DISCUSSION

Eye deformations in Lophius species generally observed as blindness and blindness has been always described in albino individuals or with pale body coloration (Alonso-Allende, 1983; Bucke et al., 1994; Landa et al., 1998;

© Published by Ege University Faculty of Fisheries, Izmir, Turkey

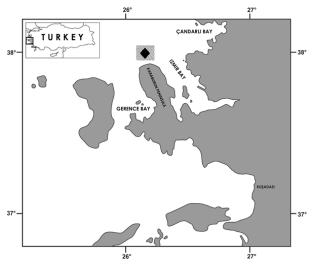

Figure 1. Sampling area of obtained one-eyed individual

Colmenero et al., 2016). One-eyed or monocularism is a very rare abnormality in *Lophius budegassa*.

Until now, there was only one report that occurred about being one-eyed and this was Monocular-leucism in SE Irish Sea, by Quigley et al. (2015). However, that species has two abnormalities. These are Monocularism and leucism. Overall, it is wrong to ignore the relations between coloration and eye deformations. However, in this report, the one specimen of *L. budegassa* has dark-brown coloration as other Lophius species. In the study of Colmenero et al. (2016), a single blind individual of *L. budegassa* was found and the coloration of that species was reported as same as in this study but in the end, they could not find the cause of blindness.

Until now, researchers focused on 4 major inducement factors that are related to eye abnormalities. These are parasitic, genetic alteration during the embryonic development of the eye structure, genetic changes, and pollution effects. According to studies of Bucke et al. (1994), there is no relationship between blindless anomaly and genetic changes or pollution effect but in the report of Colmenero et al. (2016), the microsporidian parasite S. lophii mentioned as could be associated with anatomical anomalies such as eve deformities. As a result of these inferences and previous reports, the cause of being one-eyed or monocularism is currently unknown. Based on the measurements and observation, it has been seen no significant differences except abnormal morphology as oneeyed. L. budegassa species from this research sex, length and weight measurements found as female (\mathcal{Q}), 21.7 cm and 151.1 g respectively. Comparing the pictures of two individuals of L. budegassa (Figure 2), it is clearly shown that there is an orbital cavity under the skin tissue but no eyes (Figure 3). The etiology of monocularism is currently unresolved and abnormality could be caused by environmental or genetic factors.

ACKNOWLEDGMENTS

This study supported by Ege University - Scientific Research Projects Coordination as 18-SUF-009 Scientific Research Project.

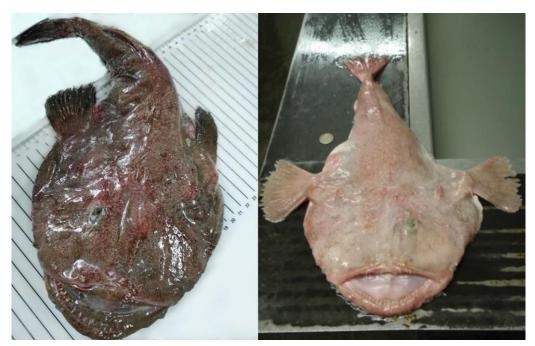

Figure 2. Left photo: Monocular abnormality in *Lophius budegasssa* (left of the eye), Central Aegean Sea, 2018. Right photo: Monocular leucism in *Lophius budegassa* (right of the eye), SE Irish Sea, January 2013. Photo: Declan Quigley

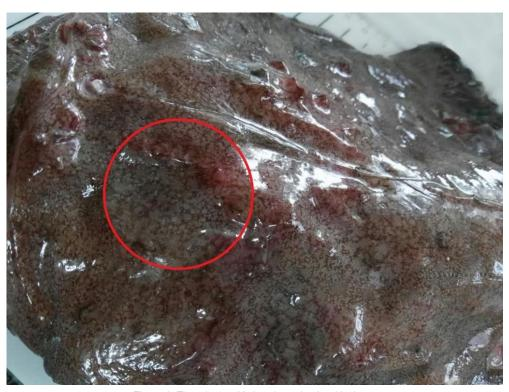

Figure 3. There is an orbital cavity under the skin tissue

REFERENCES

- Alonso-Allende, J. (1983). On a blind and partially albino angler fish catched in Galician waters (NW of Spain). *Investigacion Pesquera*, 47(2), 311-315.
- Bucke, D., Feist, S.W. & Dawson, W.A. (1994). Pathological investigations into pigment anomalies and blindness in anglerfish (*Lophius piscatorius* and *L. budegassa*) from the Celtic Deep. ICES CM 1994/G:36.
- Caruso, J. H. (1983). The systematics and distribution of the lophiid anglerfishes: II. Revisions of the genera Lophiomus and Lophius. *Copeia*, 11-30. DOI: 10.2307/1444694
- Colmenero, A. I., Demestre, M., & Sanchez, P. (2016). Occurrence of a blind Lophius budegassa in the Mediterranean Sea. *Cahiers de Biologie Marine*, 57, 161-165.
- Dardignac, J. (1988). Les pecheries du golfe de Gascogne-Bilan des connaissances.[The fisheries of the Bay of Biscay-Balance of knowledge] Rapp. Sci. Tech. IFREMER, 9: 111-130.
- Farina, A. C., Azevedo, M., Landa, J., Duarte, R., Sampedro, P., Costas, G., ... & Cañás, L. (2008). Lophius in the world: a synthesis on the common features and life strategies. *ICES Journal of Marine Science*, 65(7), 1272-1280. DOI: 10.1093/icesjms/fsn140
- Fishbase. (2019). Family details for Lophiidae https://www.fishbase.de/summary/FamilySummary.php?ID=190 (Access date: 4 February 2019)

- Issac, P., Robert, M., Le Bris, H., Rault, J., Pawlowski, L. & Kopp, D. (2017). Investigating feeding ecology of two anglerfish species, *Lophius piscatorius* and *Lophius budegassa* in the Celtic Sea using gut content and isotopic analyses. *Food webs*, 13, 33-37. DOI: 10.1016/j.fooweb.2017.08.001
- Landa, J., Pereda, P., & Barrado, J. (1998). Presence of atypical characteristics in two specimens of anglefish Lophius budegassa Spinola, 1807, caught in the Bay of Biscay. *Boletin-Instituto Espanol De Oceanografia*, 14(1/2), 123-129.
- Landa, J., Pereda, P., Duarte, R. & Azevedo, M. (2001). Growth of anglerfish (Lophius piscatorius and L. budegassa) in Atlantic Iberian waters. Fisheries Research, 51(2-3), 363-376. DOI: 10.1016/S0165-7836(01)00260-0
- Quigley, D.T.G., Flannery, K., Ní Churraidhin, S. & Wallace, E. (2015). A review of colour abnormalities in angler fish Lophius spp. in Irish and European waters. *Irish Naturalists' Journal*, 34(2): 138-145.
- Whitehead, P.J.P. (1986). Lophiidae In: Fishes of the North-eastern Atlantic and the Mediterranean, Vol. 3 (Whitehead, PJP, Bauchot, M.-L., Hureau, J.-C., Nielsen, J. & Tortonese, E., eds).